# Integumentary System Vocabulary Crossword Puzzle



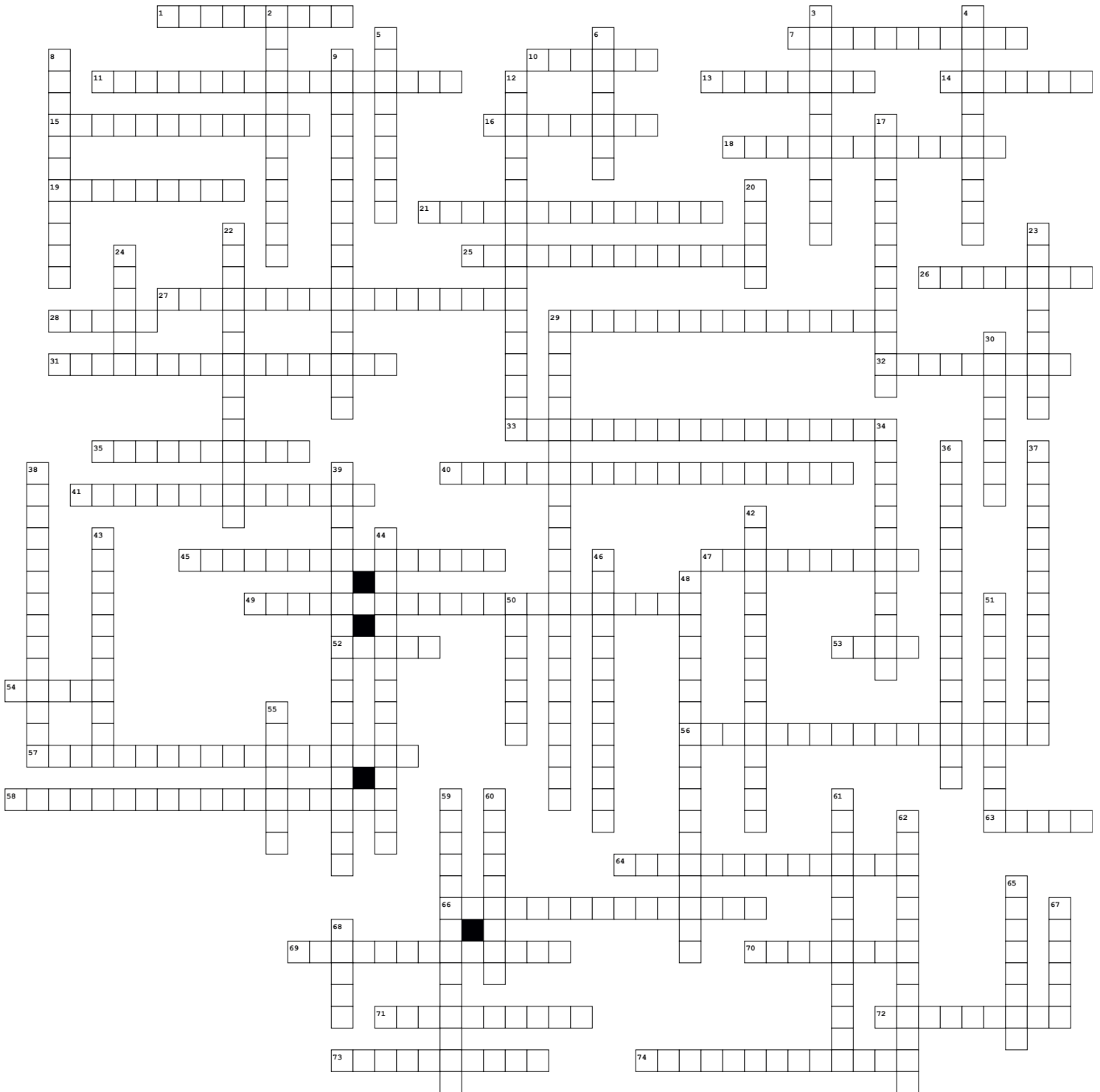

## Across

1. dark acne lesion
7. any of various clear, watery fluids in the body
10. the two membranes that cover the lungs and line the chest cavity

## Down

2. a sac from which a hair grows
3. the membrane enclosing the heart
4. rule that assesses the percentage of a burn
5. a skin disease marked by red, itchy, scaly patches

11. thin layer of cells in the epidermis
13. yellowing of the skin and whites of the eyes
14. determines skin and hair color
15. fungal infection affecting the skin between the toes
16. sudden hair loss that starts with one or more circular bald patches that may overlap
18. found in the skin, breast, eyelid and ear
19. inflamed blister in or near the mouth
21. small extensions of the dermis into the epidermis
25. lower layer of the dermis, contains dense irregular connective tissue
26. contagious bacterial skin infection forming pustules and sores
27. epidermis and papillary layer of the skin
28. oily secretion of the sebaceous glands
29. lines cavities and surfaces of blood vessels and organs
31. connective tissue that lines inner surfaces of synovial joints
32. excessive discharge of sebum from sebaceous glands
33. small muscles attached to hair follicles
35. membrane lining the cavity of the abdomen and covering organs
40. most common type of hair loss in men
41. secretes sebum into the hair follicles to lubricate skin & hair
45. superficial burn
47. thickest hair layer, contains pigment
49. cancer caused by an uncontrolled growth of abnormal squamous cells
52. covering on upper surface of the tips of fingers and toes
53. occurrence of inflamed or infected sebaceous glands in the skin
54. tiny white bumps that appear on a baby's face
56. nerve endings in the skin responsible for sensitivity
57. sensory nerve ending that is sensitive to mechanical stimuli
58. innermost layer of the skin
63. moisture exuded from the pores of the skin
64. outer layer of the dermis
66. layer between stratum granulosum and stratum basale
69. glands that secrete products into ducts
6. dead skin at the base of a fingernail or toenail
8. a mature melanin-forming cell, typically in the skin
9. sweat gland
12. most serious type of skin cancer
17. greasy deposit covering the skin of a baby at birth
20. any of the fine threadlike strands growing from the skin
22. the horny outer layer of the skin, consisting of dead cells
23. pale or white-topped pustule on the skin
24. fine, soft hair that covers the body of a fetus or newborn
29. they act as messengers between innate/active immune system
30. superficial reddening of the skin
34. major sweat glands of the human body
36. burn that affects dermis and epidermis
37. epithelial tissue that secretes mucus
38. layer of dead skin cells in the epidermis
39. organ system consisting skin, hair, nails & exocrine glands
42. burns that go through the dermis and affect deeper tissues
43. fine, short, light colored hair
44. bedsore
46. skin associate structures that serve a particular function
48. type of skin cancer that begins in the basal cells
50. dermatitis skin rash caused by contact with a certain substance
51. oval receptor cells in the skin, sense of light/shape/textures
55. fibrous protein forming the main structural constituent of hair
59. mesothelial tissue that lines certain internal cavities
60. asymmetry, border irregularity, color, diameter, evolving size
61. epidermal cell that creates keratin
62. viral infection caused by group of herpes viruses
65. a solid swelling of clotted blood within the tissues
67. skin
68. painful, pus-filled bump under the skin

- 70.** bluish discoloration of the skin
- 71.** produces hair shaft and inner/outer root sheaths of hair
- 72.** outermost layer of skin
- 73.** group of pus-filled bumps forming a connected area of infection
- 74.** deepest layer of the 5 epidermis layers